Hepatoprotective Effects of *Momordica Cymbalaria Fenzl*. against Carbon Tetrachloride Induced Hepatic Injury in Rats

Raju Koneri^{**}, R Balaraman^{*}, Firdous,^{**} Vinoth Kumar M^{*}

Department of Pharmacy, Faculty of Technology & Engineering, M S University, Vadodara

**Department of Pharmacology, Visveswarapuram Institute of pharmaceutical sciences, K R Road, Bangalore

Summary

The ethanolic extract of roots of *Momordica cymbalaria*(Cucurbitaceae) was investigated for antioxidant and hepatoprotective effects in male wistar rats.

Momordica cymbalaria (250, 500 mg/kg, p.o/14days) or silymarin (100 mg/kg p.o./14days) were administered to the Carbon tetrachloride (1.25ml/kg, ip/14days) treated rats. Serum AST, ALT, ALP, bilirubin, total protein, cholesterol, triglyceride and Hepatic glutathione (GSH) catalase (CAT) and super oxide dismutase (SOD) were estimated. Histopathology of the liver was also studied.

The extract or silymarin produced a significant (P < 0.001) hepatoprotective effect by decreasing the activity of serum AST, ALT, ALP, bilirubin, total protein, cholesterol, triglyceride hepatic lipid peroxidation and increasing the levels of antioxidants markers like hepatic glutathione (GSH), catalase (CAT), and super oxide dismutase (SOD). Centrilobular necrosis accompanied by fatty changes and ballooning degeneration were observed in group treated with carbontetrachloride where as the extract treated group showed the normal parenchymal architecture with cords of hepatocytes, portal tracts and central veins without noticeable alterations.

The ethanolic extract of roots of *Momordica cymbalaria* could protect the liver cells from carbon tetrachloride induced liver damages, by its antioxidative effect on hepatocytes.

Key words: antioxidant, carbon tetrachloride, Hepatotoprotective, *Momordica cymbalaria*,

Running title: Hepatoprotection by M. cymbalaria

Address for correspondence Dr. Raju Koneri Professor of Pharmacology Visveswarapura Institute Of Pharmaceutical Sciences Banashankari 2nd stage, Bangalore 560038 Phone 09980006191 rajukoneri@rediffmail.com

Introduction

Liver diseases, especially viral hepatitis occurs predominantly in the developing world with an enormous impact on public health and economy ¹. Carbon tetrachloride (CCl₄) is widely used in animal models to induce acute liver injury ²⁻⁴. It is generally believed that the toxicity of CCl₄ results from its reductive dehalogenation by the cytochrome P450 enzyme system into the highly reactive free radical trichloromethyl radical ⁵. Antioxidant action has been reported to play a crucial role in the hepatoprotection ⁶.

Momordica cymbalaria Fenzl (MC) (Cucurbitaceae) is a species found in the states of Karnataka and Andra Pradesh, India. Its tuber is traditionally used as an abortifacient ⁷ and also used locally for the treatment of diabetes mellitus. We have reported its antiovulatory, abortifacient activity; antiimplantation and cardio protective activities ⁸⁻¹⁰. The fruit powder and extracts of MC is previously reported to have the antidiabetic activity in experimental diabetic models ¹¹⁻¹³. However its action in relation to hepatoprotection has not been reported. In the present study an attempt has been made to elucidate the effect of MC on CCl₄ induced hepatic damage with reference to biochemical markers, antioxidant enzymes, and histopathology.

Materials and Method

Plant Material

The fresh roots of MC were collected from Gadag district, Karnataka, identified and authenticated by Dr. Sreenath, Department of Botany, Bangalore University, Bangalore. A specimen sample of the same was preserved in the herbarium of the Department of Botany, Bangalore University, Bangalore (voucher no. 18122003). The roots of MC were isolated, chopped into small pieces, dried under shade at room temperature for seven days and powdered. The powder was extracted with ethyl alcohol to get a yield of 14.1 % w/w. Dried extract dissolved in distilled water was used for the study. Phytochemical test of the extract indicated the presence of alkaloids, saponins proteins and phytosterols.

Experimental animals

Thirty male albino wistar rats weighing 100-120 g were purchased from (National Institute of Mental Health and Neuro Science) NIMHANS Bangalore. The animals were housed in polypropylene cages maintained in controlled temperature $(27 \pm 2^{\circ}C)$ and light cycle (12h light and 12 h dark) and fed with standard rat pellet diet (Amrut rat and mice feed, India) and water *ad libitum*. The animals were given a week's time to get acclimatized with the laboratory conditions. All the experimental procedures were performed according to the committee for the purpose of control and supervision of experiments on animals (CPCSEA), ministry of social justice and empowerment Government of India, norms and approved by the Institutional Animal Ethics Committee (IAEC). The oral acute toxicity study was performed using the up & down procedure (OPPTS guidelines).

Experimental Procedure

Hepatopathy was induced in animals by administration of CCl₄ intraperitoneally (i.p) at the dose of 1.25ml/kg, ip, in liquid paraffin for 14 days. The rats were equally divided into 5 groups (n=6). Group I: Control, (liquid paraffin 1.25ml/kg i.p.). Group II: CCl₄ (1.25 ml/kg, i.p/ 14days); Group III: CCl₄+ MC (250 mg/kg, *p.o*/14days); Group IV: CCl₄ and MC (500mg/kg *p.o*/14days); Group V: CCl₄+ silymarin (100 mg/kg, *p.o*/14days). At the end of the treatment, rats were sacrificed by cervical dislocation, blood samples were collected by direct cardiac puncture and the serum was used for the assay of marker enzymes. Liver was dissected out and immediately washed immediately with ice-cold saline and a homogenate was prepared in 0.1 N Tris HCl buffer (pH 7.4) and the homogenate was used for the estimation of antioxidant marker enzymes.

Serum biochemical estimations:

The activities of aspartate aminotransferase (AST), alanine aminotransferase (ALT) and alkaline phosphatase (ALP) were assayed using standard kits (SPAN India Ltd, Surat). The results were expressed as units/liter (IU/L). The levels of total protein, total billirubin, cholesterol and triglyceride were estimated in the serum using standard commercial kits from (SPAN India Ltd, Surat, India).

Assessment of hepatic Oxidative Stress marker enzymes:

The liver homogenate was centrifuged at 10,000 xg at 0^0 for 20 minutes using Remi C-24 high speed cooling centrifuge and supernant was used for the assay of lipid peroxidation (malondialdehyde content), endogenous antioxidant enzymes, reduced glutathione (GSH) catalase (CAT), and super oxide dismutase (SOD)⁻

1. Estimation of lipid peroxidation

The extent of lipid peroxidation in tissues was assessed by measuring the level of malondialdehyde (MDA) as described by Wilbur¹⁴. Briefly 1 ml of trichloroacetic acid (TCA) 20% and 2 ml of thiobarbituric acid (TBA) 0.67% were added to 2 ml of homogenate supernant. The absorbance of the mixture was recorded at 530 nm and the values were expressed as η M of MDA formed /mg of protein

2. Estimation of reduced glutathione activity

Reduced glutathione (GSH) in the rat hearts was assayed by the method described by Ellman¹⁵.Briefly 0.02ml of the homogenate supernant was added to 3ml of Ellman reagent. The changes in absorbance were read at 412 η m. The amount of glutathione was expressed as μ g of GSH/mg protein.

3. Estimation of SOD activity

The level of SOD was measured by the method of Kono¹⁶. Briefly 1.3 ml of solution A (0.1 nM EDTA containing 50 nM Na₂CO₃, pH 10.3), 0.5 ml of solution B (90 M NBTnitro blue tetrazolium dye) and 0.1 ml of solution C (20mM Hydroxylamine hydrochloride, pH6.0) were mixed and the rate of NBT reduction was recorded at 560 η m. SOD activity was expressed as unit/mg protein.

4. Estimation of Catalase activity

Catalase activity was estimated by determining the decomposition of H_2O_2 at 240 ηm in an assay mixture containing phosphate buffer as described by Hug O E Aebi ¹⁷. The activity was expressed in units as μM of H_2O_2 consumed per min/mg of protein.

Histopathological examination: Liver pieces were preserved in 10% formaldehyde solution for histopathological study. The pieces of liver were processed and embedded in paraffin wax. Sections of about 4-6 μ m were made and stained with hematoxylin and eosin and photographed.

Statistical analysis: The statistical analysis were carried out by one-way analysis of variance (ANOVA), followed by Tukey Kramer multiple comparison post-test. P values <0.05 were considered significant.

Results

Serum biochemical parameters: The activities of serum hepatic marker enzymes namely aspartate aminotransferase (AST), alanine aminotransferase (ALT) and alkaline phosphatase (ALP) showed a significant (p<0.001) increase in CCl₄ treated rats as compared to control group (Table 1). Administering MC significantly (p<0.001) reduced the levels of AST, ALT and ALP in CCl₄ treated rats as compared to the animals treated with CCl₄ alone.

When compared to control group the total serum protein concentration was significantly (p<0.001) lower and serum total billirubin was significantly (p<0.001) increased in CCl₄ treated group (Tables 1) and the levels of both significantly decreased in MC+ CCl₄ and Silymarin + CCl₄ group as compared to CCl₄ treated rats.

The level of triglycerides and cholesterol in serum showed a significant (p<0.001) increase in CCl₄ treated rats as compared to those of control group. Treatment with MC or silymarin in CCl₄ treated rats showed a significant decrease in triglycerides and cholesterol levels as compared to CCl₄ treated rats.

Hepatic Oxidative Stress parameters: Malondialdehyde (MDA) level was significantly (p<0.001) increased and the levels of GSH, CAT and SOD were significantly (p<0.001) decreased in CCl₄ treated rats when compared with those of the animals in control group. Administering MC (250 and 500 mg/kg) in CCl₄ administered rats significantly decreased malondialdehyde (MDA) and increased the levels of GSH, CAT and SOD (Table 2). The results are well comparable with silymarin + CCl₄ administered group.

Koneri et al.

Groups	Treatment	AST IU/L	ALT IU/L	ALP IU/L	Total Protein	Total Billirubin	Cholestero l	Triglyceride s
					gm/dl	μm/L	mg/dl	mg/dl
Ι	Normal	56.32	33.84	43.96	6.62	0.42	110.19	129.46
	control	±2.57	±1.61	±1.80	±0.12	±0.02	±2.13	±2.20
		0.5.5.		1050	0		10.7.0	1.57.00
II	CCl ₄	95.76 ±4.09 ^{†††}	59.20 ±3.3 ^{†††}	$106.2 \pm 2.97^{\dagger\dagger\dagger}$	4.79 ±0.27 [†]	1.54 ±0.25 ^{†††}	195.8 ±3.55 ^{†††}	167.20 ±3.57 ^{†††}
III	MC	67.48	41.32	68.10	5.85	0.61	132.38	141.16
	250mg/kg	$\pm 2.60^{***}$	$\pm 1.47^{***}$	$\pm 2.55^{***}$	$\pm 1.08^{*}$	±0.13***	±2.44 ^{***}	±3.19***
	+CCl ₄							
IV	MC	57.88	31.39	41.51	6.87	0.50	115.53	132.94
	500mg/kg	$\pm 1.41^{***}$	$\pm 2.07^{***}$	$\pm 1.65^{***}$	$\pm 1.03^{*}$	$\pm 0.03^{***}$	$\pm 2.67^{***}$	±3.61***
	+CCl ₄							
V	Silymarin	58.05	37.32	50.49	6.40	0.48	119.87	134.92
	100mg/kg	$\pm 2.60^{***}$	±1.72***	$\pm 1.59^{***}$	$\pm 0.16^{*}$	$\pm 0.03^{***}$	±1.92***	±2.43***
	+CCl ₄							

Table 1 Effect of Ethanolic extract of *Momordica cymbalaria* (MC) in Carbon tetrachloride (CCl₄) treated rats (1.25mg/kg, ip) on serum biochemical parameters

Values expressed as mean \pm SEM, n=6; ^{†††}P<0.001, [†]P<0.05 considered statistically significant as compared to normal control group; ***P<0.001, *P<0.05 considered statistically significant as compared to carbon tetrachloride treated group

Table 2 Effect of ethanolic extract *Momordica cymbalaria* (MC) on the hepatic oxidative stress parameters in Carbon tetrachloride (CCl₄) (1.25mg/kg, ip) treated rats

Groups	Treatment	LPO ηm of MDA / mg of protein	GSH μg /mg of protein	CAT μm H ₂ O ₂ /mg of protein	SOD U/mg of protein
I	Normal control	0.74 ±0.08	6.67 ±0.15	8.40 ±0.57	7.45 ±0.95
п	CCl ₄	1.99 ±0.26 ^{†††}	2.76 ±0.43 ^{†††}	$4.91 \pm 0.88^{\dagger}$	4.73 ±1.08 [↑]
ш	MC 250mg/kg +CCl ₄	1.40 ±0.17*	3.77 ±0.68 [*]	6.8 ±0.75 [*]	6.68 ±0.74 [*]
IV	MC 500mg/kg +CCl ₄	0.79 ±0.05 ^{***}	6.89 ±0.26 ^{***}	8.32 ±0.93*	7.39 ±0.83 [*]
V	Silymarin 100mg/kg +CCl ₄	0.69 ±0.13 ^{***}	6.59 ±0.47 ^{***}	8.42 ±1.13 [*]	7.59 ±0.64 [*]

Values expressed as mean \pm SEM, n=6; ^{†††} P<0.001, [†]P<0.05 considered statistically significant as compared to normal control group; ***P<0.001,*P<0.05 considered statistically significant as compared to Isoproterenol control group

Histopathological observation: Histopathological study of liver from control group animals showed a normal hepatic architecture. (Figure 1a) In CCl_4 treated group, severe hepatotoxicity was evidenced by centrilobular necrosis accompanied by fatty changes and ballooning degeneration (Figure 1b).Treatment with MC or silymarin to carbon tetrachloride treated rats exhibited almost normal architecture (Figure 1c, d & e).

Fig1. Effect of ethanolic extract *Momordica cymbalaria* (MC) on the Histopathological pictures of Carbon tetrachloride (CCl_4) (1.25mg/kg, ip) treated rats

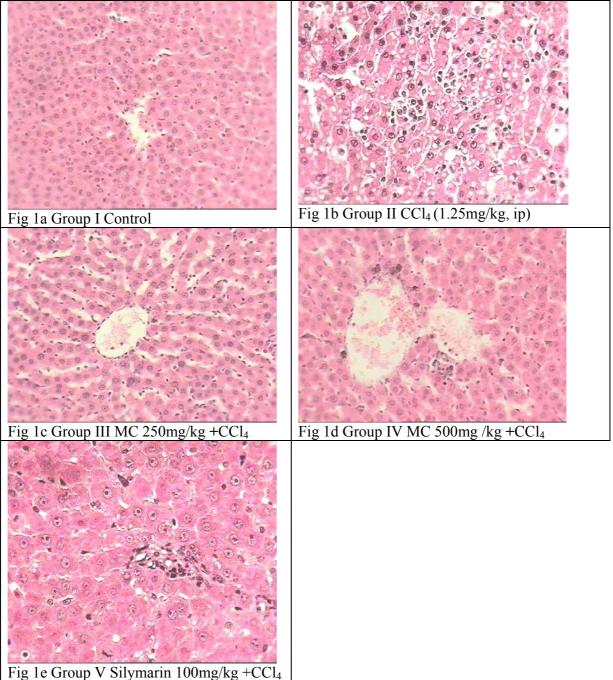

Discussion

Liver injury induced by CCl₄ is the best characterized system of xenobiotic-induced hepatotoxicity and is commonly used models for the screening of anti-hepatotoxic and/ or hepatoprotective activities of drugs⁵. The changes associated with CCl₄- induced liver damage are similar to that of acute viral hepatitis¹⁸. It has been established that carbon tetrachloride accumulates in hepatic parenchymal cells and gets metabolically activated by cytochrome P-450 dependent monoxygenases form trichloromethyl free radical $(CCl_3 \bullet)$. These free radicals alkylates cellular proteins and other macromolecules with a simultaneous attack on polyunsaturated fatty acids in the presence of oxygen to produce lipid peroxides, leading to liver damage¹⁹. Lipid peroxidation will initiate pathological changes such as depression of protein synthesis²⁰, elevation of serum marker enzymes such as AST, ALT and ALP²¹depletion of glutathione content, catalase activity²²and further increase in lipid peroxidation 23 . SGPT is more specific to the liver and a better parameter for detecting liver damage²⁴. MC at the dose of 250 and 500 mg/kg and decreased the levels of both AST and ALT significantly in CCl₄ treated rats indicating maintaince of functional integrity of hepatic cell membrane. Serum ALP and bilirubin levels are also related to the status and function of hepatic cells. Increase in serum ALP is due to increased synthesis, in presence of increasing biliary pressure²⁵. In the present study MC at both the doses has been found to reduce both serum ALP and bilirubin in the treated groups compared with the untreated ones. The site specific oxidative damage of some of the susceptible amino acids of proteins is regarded as the major cause of metabolic dysfunction during pathogenesis²⁶. Hypoalbuminaemia is most frequent in the presence of advanced chronic liver diseases. Hence decline in total protein content can be deemed as a useful index of the severity of cellular dysfunction in chronic liver diseases. The lowered level of total proteins recorded in the serum as well as liver of CCl₄ treated rats reveals the severity of hepatopathy. MC treated rats maintained near normalcy of total protein level. Stimulation of protein synthesis has been advanced as a contributory hepatoprotective mechanism, which accelerates the regeneration process and the production of liver cells²⁷. Treatment with CCl₄ increases the levels of total lipids, total triacyl glycerols and total cholesterol in liver²⁸. Presence of significantly high concentration of total lipids and cholesterol in the serum of CCl₄ treated animals and maintaince of these towards near normal values in MC administered rats demonstrates the hepatoprotective effect of MC. Malondialdehyde (MDA) levels in tissue were found to be significantly elevated in CCl₄ treated rats. This toxic effect is the consequence of CCl₄ activation by cytochrome P450 to trimethyl radical (CCl₃ •) which readily reacts with oxygen to form trichloromethyl peroxyl radicals (CCl₃O₂•)²⁹ (Tappel AC, 1973).These free radicals trigger cell damage through two mechanisms namely covalent binding to cellular macromolecules and lipid peroxidation which affect the ionic permeability of the membrane preventing the disintegration and solubilization of membrane structure. The diminished lipid peroxidase activity after treatment with the MC may be attributed to the antioxidant activity of the plant by scavenging the CCl_3 • free radical generated due to the metabolic transformation of CCl_4 in the liver. Glutathione content in the liver plays a primary role in the protection against trichloromethyl radical-induced liver damage.

It has been suggested that the lipid peroxidases generated after CCl₄ treatment is eliminated by glutathione peroxidase in the presence of glutathione, thus curbing the propagation of lipid peroxidation⁵. The present study found a significant decrease in hepatic glutathione, SOD and catalase levels following CCl₄ exposure. MC treatment significantly increased their levels which clearly indicate the effect of extract in quenching the reactive intermediates and radical species generated during oxidative stress Histopathological studies also provided supportive evidence for the biochemical analysis. The MC treated group showed the normal parenchymal architecture without noticeable alterations compared to group II (Fig. 1a). Centrilobular necrosis accompanied by fatty changes and ballooning degeneration were observed in group treated with CCl₄.

In conclusion, the results of this study demonstrate that ethanolic extract of *Momordica* cymbalaria Fenzl. has a potent hepatoprotective action upon CCl_4 induced hepatic damage in rats. Our results show that the hepatoprotective effects may be due to its antioxidant and free radical scavenging properties.

References

- 1. Simonsen L, Kan A, Lloy J. Unsafe infections in the developing world and transmission of blood borne pathogens. Bull World Health Organ 1999;7: 789 800
- Mizuoka H, Shikata N, Yang J, Takasu M, Inoue K Tsubura A. Biphasic effect of colchicine on acute liver injury induced by carbon tetrachloride or by dimethylnitrosamine in mice. J Hepatol 1999;1:825 – 33
- 3. Rao PS, Mangipudy RS, Mehendale HM. Tissue injury and repair as parallel and opposing responses to CCl4 hepatotoxicity: a novel dose-response. Toxicology 1997;118:181 93
- 4. Czaja MJ, Xu J and Alt E. Prevention of carbon tetrachlorideinduced rat liver injury by soluble tumor necrosis factor receptor. Gastroenterology 1995;108: 849 54
- 5. Recknagel RO, Glende EA, Dolak JA and Waller RL. Mechanisms of carbon tetrachloride toxicity. Pharmacol Ther 1989;43:139 54.
- 6. Galati EM, Mondello MR,Lauriano ER,Taviano MF,Galluzzo, Miceli N. Opuntia ficus indica (L.) Mill. fruit juice protects liver from carbon tetrachloride-induced injury. Phytother Res. 2005;19(9):796-800
- Nadkarni AK, Nadkarni KM. Cucurbitaceae. Indian Metria Medica 2nd ed. Bombay: Popular Book Depot. 1982;755
- 8. Koneri R, Balaraman R, Saraswati CD. Antiovulatory and abortifacient potential of the ethanolic extract of roots of *Momordica cymbalaria* Fenzl in rats. Indian J Pharmacol 2006;38:111-114

- 9. Koneri R, Saraswati CD, Balaraman R., Ajeesha EA. Antiimplantation activity of the ethanolic root extract of *Momordica cymbalaria* Fenzl in rats. Indian J Pharmacol 2007;39:90-96
- 10. Koneri R, Balaraman R, Hariprasad, VinothKumar M, Ali A. Cardioprotective effect of Momordica Cymbalaria fenzl in rats with Isoproterenol-induced Myocardial injury. Journal of Clinical and Diagnostic Research 2008;2:699-705
- 11. Kameswararao B, Kesavulu MM, Apparao C. Evaluation of antidiabetic effect of momordica cymbalaria fruit in alloxan-diabetic rats Fitoterpia 2003;74:7-13.
- 12. Kameswararao B., Kesavulu MM, Ch Apparao. Antihyperglycemic activity of momordica cymbalaria in alloxan diabetic rats. J. Ethnopharmacol 2001;78: 67-71
- 13. Kameswararao B, Kesavulu MM, Giri R, Apparao C. Antidiabetic and hypolipidemic effect of Momordica Cymbalaria Hook. fruit powder in alloxan-diabetic rats J. Ethnopharmacol 1999;67:103-09
- 14. Wilbur KM, Bernheim F, Shapiro OW. Determination of lipid peroxidation. Arch Biochem 1949; 24: 305-310.
- 15. Ellman GL. Tissue sulfhydryl group. Arch. Biochem. Biophys 1959;82: 70-77
- 16. Kono Y. Generation of superoxide radical during auto-oxidation of hydroxyalamine and an assay for superoxide dismutase. *Arch Biochem Biophys* 1978;186:189-95
- Hugo EB. Oxidoreductase activity on groups other than CHOH: Catalase. In: Colowick SP, Kaplan NO, Packer L ed. Methods in Enzymalogy vol 105 London: Academic Press 1984; 121-25
- Hamid NM Diphenyl Dimethyl Bicarboxylate as an Effective Treatment for Chemical-Induced Fatty Liver in Rats. African Journal of Biomedical Research, 2006;9(2):77-81
- 19. Recknagel, R.O. A new direction in the study of carbon tetrachloride hepatotoxicity. Life Sci 1983; 33: 401-408
- 20. Faroon O, De Rosa CT, Smith L. Carbon tetrachloride: Health effects toxicokinetics, human exposure and environmental fate. Toxic Indust Health 1994; 10: 4–20.
- 21. Zimmerman HJ, Seeff LB. Enzymes in hepatic disease In: Goodly, E.E., (Ed), Diagnostic Enzymology, Lea and Febiger, Philadelphia. 1970; 24-26.

- 22. Kamiyama T, Sato C, Liu J. Role of lipidperoxidation in acetaminophen induced hepatotoxicity; comparison with carbontetrachloride. Toxicol Lett 1993;66: 7-12
- 23. Recknagael R. Carbon tetrachloride hepatotoxicity. Pharmacological Review 1967;19: 145-196
- 24. Willianson EM, Okpako DT, Evans FJ. Selection, preparation and pharmacological evaluation of plant material, John Wiley, England, 1996; 13
- 25. Moss DW, Butterworth PJ Enzymology and Medicine. Pitman Medical, London, 1974;139
- 26. Uday Bandyopadhyay, Das D, Banerjee KR. Reactive oxygen species: Oxidative damage and pathogensis. Curr Sci 1999;77:658-66
- 27. Awang D. Milk Thistle. Can Pharm J. 1993; 23:749-54.
- 28. Seakins A, Robinson DS. The effect of administration of carbon tetrachloride on the formation of plasma lipoproteins in the rat. *Biochem* 1963;86:401-7
- 29. Tappel AC. Lipid peroxidation damage to cell components. Federal Proceedings 1973; 32: 1870-1874