EVALUATION OF ANTIHYPERCHOLESTEROLEMIC ACTIVITY OF ANTICHOL AGAINST CHOLESTEROL COCKTAIL INDUCED HYPERCHOLESTEROLEMIA IN RATS

Venu Pamidiboina¹, Satheesh Hanakere Chikkaboraiah¹, Rema Razdan², Praveen Thaggikuppe Krishnamurthy³*

¹ Visvesvarapura Institute Of Pharmaceutical Sciences, Banashankari 2nd stage, Bangalore-560070, Karnataka, India.

² Dept. of Pharmacology, Al Ameen College of Pharmacy, Hosur Road, Bangalore-560027, Karnataka, India.

³ TIFAC CORE HD, J.S.S. College of Pharmacy, Ooty 643001, Tamilnadu, India.

Summary

In the present study Antichol, a polyherbal formulation was evaluated for its antihypercholesterolemic activity against cholesterol cocktail induced hypercholesterolemia in rats. Antichol, at an oral dose of 0.25 and 1.25 mg/kg, significantly prevented the cholesterol cocktail induced changes in the serum glucose, lipid profile (triglyceride, total cholesterol, LDL cholesterol and VLDL cholesterol) and ALP levels (p<0.05). In addition, it also significantly prevented the cholesterol induced fatty degeneration of the liver and changes in the liver antioxidant enzymes (SOD, GSH and catalase). Based on the above results it may be concluded that, the polyherbal formulation, Antichol, shows a significant protection against cholesterol cocktail induced hypercholesterolemia in rats. The above activity of Antichol may be attributed to its beneficial effects on the *in vivo* antioxidant system.

Keywords: Metabolic disorder; Hyperlipidemia; Cholesterol; Antichol; Lovastatin; Lipidperoxidation.

^{*}For correspondence:

Praveen T.K. Lecturer TIFAC CORE HD JSS College of Pharmacy 20, Rocklands Ooty-643 001 Tamilnadu, India Telefax: +91 423 2447135 E mail: praveentk7812@yahoo.co.in

Introduction

Atherosclerosis is a leading cause of deaths due to heart attack (CHD) and stroke. This disease is a form of thickening and/or hardening of the arteries, and is characterized by plaque build-up in both large and medium size vessels such as the aorta or carotid arteries. Atherosclerosis actually accounts for 75% of all deaths from cardiovascular diseases (1). Oxidative processes may play an important role in the pathogenesis of many chronic diseases, including atherosclerosis, cancer, arthritis, eye disease, and reperfusion injury during myocardial infarction. Data from in vitro and in vivo studies suggest that oxidative damage to low-density lipoprotein (LDL) promotes several steps in atherogenesis, including endothelial cell damage, foam cell accumulation, and growth and synthesis of autoantibodies (2-9). In addition, animal studies suggest that free radicals may directly damage arterial endothelium, promote thrombosis, and interfere with normal vasomotor regulation (10-12). Oxidative damage may enhance atherogenesis by a cascade of reactions. . In vitro data have demonstrated the possible role of these antioxidants in preventing or slowing various steps in atherogenesis by inhibiting the oxidation of LDL or other free radical reactions. These antioxidants have also been shown to prevent experimental atherogenesis in many but not all animal models of atherosclerosis (13, 14).

Antichol, a polyherbal formulation manufactured by Bangalore Pharmaceutical & Research Laboratories Pvt. Ltd., Bangalore, India, contains aqueous extracts of *Curcuma longa* (45 %w/w), *Commiphora mukul* (10 %w/w), *Emblica officinalis* (10 %w/w), *Terminalia arjuna* (10 %w/w), *Terminalia belerica* (7 %w/w), *Terminalia chebula* (5 %w/w), *Garcinia cambogia* (8 %w/w) and *Pterocarpus marsupium* (5 %w/w). In the present study the polyherbal formulation, Antichol, was tested for its antihypercholesterolemic activity against cholesterol cocktail induced hypercholesterolemia in rats

Materials and Methods

Animals:

Male Sprague-Dawley rats (150-180g) were obtained from NIMHANS, Bangalore. They were maintained under controlled conditions with free access to standard rodent pellet diet (Amrit feeds Ltd., Bangalore.) and drinking water in plastic bottle with stainless steel sipper tube. All experiments were done according to CPCSEA guidelines after getting the approval of the Institutional Animal Ethics Committee.

Drugs and chemicals:

Lovastatin was a gift sample from Micro Labs Ltd., Bangalore, India. Cholesterol was purchased from LOBA chemicals, Mumbai, India. ASAT, ALAT, ALP, triglycerides, total cholesterol, HDL cholesterol, VLDL cholesterol, LDL cholesterol and glucose diagnostic kits were obtained from Merck Ltd., Mumbai, India. The other chemicals and reagents used were of analytical grade.

Dose selection:

Based on the clinical oral dose of Antichol (2-6 g/day), it was decided to use two dose levels of 0.25 and 1.25 g/kg, p.o., in rats.

Preparation of cholesterol cocktail:

Cholesterol cocktail was prepared by dissolving 100 g cholesterol, 30 g propylthiouracil, and 100 g cholic acid in 1000 ml of peanut oil.

Antihypercholesterolemic activity in rats:

Animals were divided into five groups of six each. Group 1 was administered vehicle (peanut oil 10 ml/kg, p.o.) and served as normal, Group 2 was administered cholesterol cocktail (10 ml/kg, p.o.) and served as control, Group 3 was administered lovastatin (40 mg/kg, p.o.) along with cholesterol cocktail (10 ml/kg, p.o.), Group 4 was administered antichol (0.25 g/kg, p.o.) along with cholesterol cocktail (10 ml/kg, p.o.), and Group 5 was administered antichol (1.25 g/kg, p.o.) along with cholesterol cocktail (10 ml/kg, p.o.), and Group 5 was administered antichol (1.25 g/kg, p.o.) along with cholesterol cocktail (10 ml/kg, p.o.). All the animals received their assigned treatments for a period of 50 days. On day 51 the overnight fasted animals were anesthetized with ether and the blood was collected from retro-orbital plexus, the serum was separated and used for the estimation of triglycerides, total cholesterol, HDL cholesterol, LDL cholesterol, VLDL cholesterol, glucose, ASAT, ALAT and ALP using Merck diagnostic kits. After blood collection the animals were culled by deep ether anesthesia and the liver was excised and part of the liver was used for the estimation of liver SOD, GSH, catalase and lipid peroxide levels using standard procedures and the remaining part was fixed in 10% neutral buffered formalin for histopathological analysis.

Statistical analysis:

The data was represented as mean \pm S.E.M. Results were analyzed statistically by oneway ANOVA followed by Dunnett's multiple comparison test using Prism software (Version 4). The minimum level of significance was set at p < 0.05.

Results

Effect of antichol on serum biochemical parameters:

Antichol at a dose of 0.25 and 1.25 g/kg, p.o., significantly prevented the cholesterol cocktail induced elevation in the serum triglycerides, total cholesterol, LDL cholesterol, VLDL cholesterol, glucose and ALP in a dose dependent manner (p<0.05). Antichol at a dose of 1.25 g/kg, shows a non significant protection against cholesterol induced changes in serum HDL cholesterol, ASAT and ALAT levels. The standard, Lovastatin (40 mg/kg, p.o.) shows significant protection on all these parameters except on serum glucose, ASAT, ALAT and ALP levels (Table 1).

Effect of antichol on liver antioxidant parameters:

Antichol at a dose of 1.25 g/kg, p.o., significantly prevented the cholesterol cocktail induced decrease in the liver GSH, SOD and catalase levels (p<0.05) and also showed a non significant protection against the cholesterol cocktail induced raise in MDA levels. The standard, lovastatin (40 mg/kg, p.o.), showed no significant protection against cholesterol cocktail induced changes in the liver MDA, GSH, SOD and catalase levels (Table 2).

Effect on antichol on liver histopathology:

Antichol at a dose of 1.25 g/kg, p.o., and shows moderate degree of protection against cholesterol induced changes in the liver architecture, such as loss of architecture, swollen hepatocytes and sinusoidal spaces and on the fatty degeneration. The standard, lovastatin (40 mg/kg, p.o.), shows a moderate degree of protection against cholesterol induced histopathological changes (Figure 1).

Discussion

In the present study antichol significantly prevented the cholesterol induced changes in the serum glucose, lipid profile and liver antioxidant enzymes and changes in the liver histopathology. It was well established that the oxidative stress plays an important role in the pathogenesis of atherosclerosis (10-14). Preparations with potential antioxidant activity may be useful in the prevention of atherosclerosis. Antichol formulation contains aqueous extracts of Curcuma longa, Commiphora mukul, Emblica officinalis, Terminalia arjuna, Terminalia belerica, Terminalia chebula, Garcinia cambogia and Pterocarpus marsupium, the antioxidant properties of these plants have been well documented, in addition to their beneficial effects on the lipid metabolism (15-20). The anti-atherosclerotic activity of antichol, therefore, may be attributed to its ability to reduce the oxidative stress in vivo and its beneficial effects of the lipid metabolism. In conclusion, the results of the present study indicate that the antichol formulation shows significant anti-atherosclerotic activity against cholesterol cocktail induced atherosclerosis in rats.

Pamidiboina *et al*.

Group	Treatment	Triglyceride (mg/dl)	Total cholesterol (mg/dl)	HDL cholesterol (mg/dl)	LDL cholesterol (mg/dl)	VLDL cholesterol (mg/dl)	Glucose (mg/dl)	ASAT u/l	ALAT u/l	ALP u/l
1 (Normal)	Peanut oil, (10 ml/kg, p.o.)	102.8 ± 0.6	100.4 ± 1.6	54.3 ± 1.2	25.5 ± 1.9	20.6 ± 0.1	76.9 ± 1.0	89.4 ± 0.8	48.4 ± 0.6	215.9 ± 5.6
2 (Control)	Cholesterol cocktail (10 ml/kg, p.o.)		173.1 ± 0.6 [#]	$36.2 \pm 1.3^{\#}$	79.5 ± 1.7 [#]	50.5 ± 1.2 [#]	153.8 ± 2.8 [#]	122.9 ± 5.9 [#]	103.1 ± 1.9 [#]	335.8±14.6 [#]
3	Lovastatin (40 mg/kg, p.o.)	$211.3 \pm 9.6^*$	$151.6 \pm 6.7^*$	$45.5 \pm 1.7^{*}$	$68.9 \pm 1.7^{*}$	$42.3 \pm 1.6^*$	141.2 ± 5.5	128.3 ± 5.9	106.7 ± 3.5	318.1 ± 7.1
4	Antichol (0.25 g/kg, p.o.)	$206.4 \pm 3.9^*$	$135.8 \pm 4.7^{*}$	38.2 ± 2.9	$53.3 \pm 3.1^*$	$36.6 \pm 2.5^*$	$122.0 \pm 2.1^*$	126.7 ± 4.2	107.9 ± 3.8	271.1 ± 9.6 [*]
5	Antichol (1.25 g/kg, p.o.)	$188.7 \pm 3.3^*$	$123.9 \pm 5.9^{*}$	44.4 ± 3.5	$41.1 \pm 3.0^{*}$	$35.3 \pm 2.5^*$	$101.5 \pm 5.2^*$	108.8 ± 7.2	103.2 ± 4.6	$259.6 \pm 9.4^{*}$

Values are mean \pm SEM, n=6, #: p<0.05 when compared to group 1, *: p<0.05 when compared to group 2.

Pamidiboina *et al*.

Group	Treatment	MDA (µM/mg tissue)	GSH (µM/mg tissue)	SOD (u/mg tissue)	Catalase (u/mg tissue)
1 Normal	Peanut oil, (10 ml/kg, p.o.)	0.81 ± 0.05	5.99 ± 0.44	12.20 ± 0.33	8.57 ± 0.35
2 Control	Cholesterol cocktail (10 ml/kg, p.o.)	$1.20 \pm 0.14^{\#}$	$2.32 \pm 0.33^{\#}$	$6.81 \pm 0.35^{\#}$	$3.76 \pm 0.50^{\#}$
3	Lovastatin (40 mg/kg, p.o.)	1.27 ± 0.18	2.88 ± 0.51	8.04 ± 0.40	3.00 ± 0.33
4	Antichol (0.25 g/kg, p.o.)	1.27 ± 0.11	2.84 ± 0.34	7.19 ± 0.37	3.08 ± 0.34
5	Antichol (1.25 g/kg, p.o.)	0.93 ± 0.08	$4.57 \pm 0.25^{*}$	$11.06 \pm 0.45^{*}$	$5.97 \pm 0.38^{*}$

Table 2. Effect of antichol on liver antioxidant parameters

Values are mean \pm SEM, n=6, #: p<0.05 when compared to group 1, *: p<0.05 when

compared to group 2

Pamidiboina et al.

Figure 1. Effect of antichol on liver histopathology

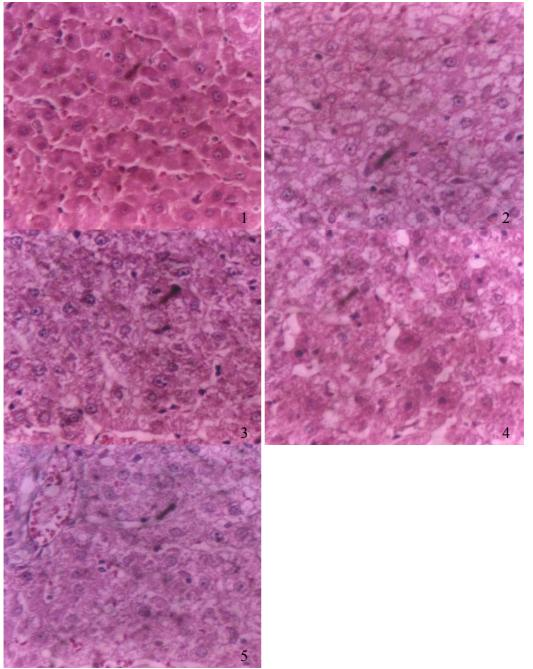

1: Group 1(Normal) showing normal appearance of the liver; 2: Group 2 (Control) showing severe degenerative changes such as loss of architecture, swollen hepatocytes and sinusoidal spaces and fatty degeneration; 3: Group 3 (Lovastatin 40 mg/kg, p.o.) showing no protection against cholesterol induced degenerative changes; 4: Group 4 (Antichol 0.25 g/kg, p.o.) showing no protection against cholesterol induced degenerative changes; 5: Group 5 (Antichol 1.25 g/kg, p.o.) showing moderate degree of protection (H&E, 500x).

References

- 1. Asha SK, Vijayalakshmi NR. Impact of certain flavonoids on lipid profiles potential action of Garcinia Combogia flavonoids. Phytother Res 2001; 15: 395-400.
- Ashfaq, S., Abramson, J.L., Jones, D.P., Rhodes, S.D., Weintraub, W.S., Hooper, W.C., Vaccarino, V., Harrison, D.G. and Quyyumi, A.A. The relationship between plasma levels of oxidized and reduced thiols and early atherosclerosis in healthy adults. J Am College Cardiol 2006; 47: 1005–1011.
- Aviram, M., Billecke, S., Sorenson, R., Bisgaier, C., Newton, R., Rosenblat, M., Erogul, J., Hsu, C., Dunlop, C. and La Du, B. Paraoxonase active site required for protection against LDL oxidation involves its free sulfhydryl group and is different from that required for its arylesterase/paraoxonase activities: selective action of human paraoxonase allozymes Q and R. Arterioscler Thromb Vasc Biol 1998; 18:1617–1624.
- 4. Babu PS, Stanely Mainzen prince P. Antihyperglycaemic and antioxidant effect of hyponidd, an ayurvedic herbomineral formulation in streptozotocin induced diabetic rats. J Pharm Pharmacol 2004; 56(11): 1435-1442.
- 5. Beckman JS, Beckman TW, Chen J, Marshall PA, Freeman BA. Apparent hydroxyl radical production by peroxynitrite: implications for endothelial injury from nitric oxide and superoxide. Proc Natl Acad Sci 1990; 87: 1620–1624.
- 6. Farboodniay Jahromi MA, Anil B. Antihyperlilpidemic effect of flavonoids from Pterocarpus marsupium. J Nat Prod 1993; 56(7): 989-994.
- Fogelman AM, Shechter I, Seager J, Hokom M, Child JS, Edwards PA. Malondialdehyde alteration of low density lipoproteins leads to cholesteryl ester accumulation in human monocyte-macrophages. Proc Natl Acad Sci 1980; 77: 2214– 2218.
- Ganju L, Karan D, Chandra S, Srivastava KK, SawhneyRC, Selvamurthy W. Immnomodulatory effects of agents of plant origin. Biomed Pharmacother 2003; 57(7): 296-300.
- 9. Gerrity RG. The role of the monocyte in atherogenesis: I. Transition of blood-borne monocytes into foam cells in fatty lesions. Am J Pathol 1981; 103: 181–190.
- 10. Goldstein JL, Ho YK, Basu SK, Brown MS. Binding site on macrophages that mediates uptake and degradation of acetylated low density lipoprotein, producing massive cholesterol deposition. Proc Natl Acad Sci 1979; 76: 333–337.
- 11. Hessler JR, Morel DW, Lewis LJ, Chisolm GM. Lipoprotein oxidation and lipoprotein induced cytotoxicity. Arteriosclerosis 1983; 3: 215–222.
- 12. Marcus AJ, Silk ST, Safier LB, Ullman HL. Superoxide production and reducing activity in human platelets. J Clin Invest 1977; 59:149–158.
- 13. Miquel J, Bernd A, Sempere JM, Diaz-Alperi, Ramirez. The Curcuma antioxidants: Pharmacological effects and prospects for future clinical use. Arch Gerontal Geriatric 2002; 34(1): 37-46.
- 14. Quinn MT, Parthasarathy S, Fong LG, Steinberg D. Endothelial cell-derived chemotactic activity for mouse peritoneal macrophages and the effects of modified forms of low density lipoprotein. Proc Natl Acad Sci 1985; 82: 5949–5953.
- 15. Salonen JT, Yla-Herttuala S, Yamamoto R, et al. Autoantibody against oxidised LDL and progression of carotid atherosclerosis. *Lancet* 1992; 339: 883–887.

- 16. Saran M, Michel C, Bors W. Reaction of NO with O₂•– implications for the action of endothelium-derived relaxing factor (EDRF). Free Radic Res Commun 10: 221–6.
- Schaffner T, Taylor K, Bartucci EJ, Fischer-Dzoga K, Beeson JH, Glagov S, and Wissler RW. 1980. Arterial foam cells with distinctive immunomorphologic and histochemical features of macrophages. Am J Pathol 1990; 100: 57–80.
- Steinberg D, Parthasarathy S, Carew TE, Khoo JC, Witztum JL. Beyond cholesterol. Modifications of low-density lipoprotein that increase its atherogenicity. N Engl J Med 1989; 320: 915–924.
- 19. Urizar Nancy L, Moore David D. Gugulipid, A natural cholesterol lowering agent. Annu Rev Nutr 2003; 23:303-313.
- 20. Yagi K. Increased serum lipid peroxides initiates atherogenesis. Bioassays 1984; 1: 58-60.