Wound healing effect of Rosemary and Chamomile combination in rat

Amir Hossein Abdolghaffari¹, Parvin Mahdaviani¹, Saeed Fallah-Bonekohal^{1,2}, Seyedeh-Farnaz Ghasemi-Niri², Reza Hagiaghaei³, Seyed-Mehdi Banan-Khojaste², Maryam Baeeri¹, Mohammad Abdollahi¹

¹Faculty of Pharmacy and Pharmaceutical Sciences Research Center, Tehran University of Medical Sciences, Tehran, Iran

²Faculty of Natural Sciences, University of Tabriz, Tabriz, Iran

³Department of Pharmacology, Institute of Medicinal Plants, ACECR, Tehran, Iran

Correspondence: Mohammad Abdollahi, Faculty of Pharmacy and Pharmaceutical Sciences Research Center, Tehran University of Medical Sciences, Tehran, Iran, Email: <u>mohammad.abdollahi@utoronto.ca</u>

Summary

The purpose of this study was to evaluate healing effect of *Rosemarinus officinalis's* extract (ROE) *and Matricaria chamomilla's* extract (MCE) and their combination (ROE-MCE) on experimental cutaneous burn injury.

Animals were separated into four groups to receive extracts control, ROE or MCE and the combination in a cream base three times daily for 15 days starting 12 hour post induction of burn injury using a device to produce 200°C heat. The wound image was captured on a daily basis up to 15 days and then evaluated by Image Mixel software. Samples from the wound area were obtained on the end of treatment for histopathology examination.

The percentage of the wound healing in the ROE, MCE, ROE-MCE, and control groups were 48.2, 56.5, 88.5, and 9.8 indicating that combination group was much effective than other groups. Histological examination showed that re-epithelialization of wound area was much better when combination therapy was used. The results of this study raise the possibility of potential efficacy of ROE-MCE combination in accelerating cutaneous burn injury.

Key words: healing, Rosmarinus oficinalis, Matricaria chomomilla, wound, burn injury

Introduction

One of the severe injuries that caused by burn wound is acute cutaneous injury (1). Following a burn injury, biologic responses slightly result in increasing numerous chemical mediators, such cvtokines. phospholipase A2, platelet-activating factor. as type Π eicosanoids. polymorphonuclear leukocyte elastase, complement, endothelin-1, thrombomodulin, nitric oxide, and adhesion molecules, in the acute phase of burn injury. On the other hand, infection increases levels of chemical mediators rapidly and affects the intensity of illness (2-8). Repression of infection is an important factor for rating of burn-wound healing. Healing of burn injuries is a complex, well-orchestrated physiological event involving a series of dynamic events, including formation of fibrin clot, inflammatory response, tissue granulation (re-epithelialisation and angiogenesis), matrix formation, and remodeling (9).

Matricaria chamomilla (chamomile) is an herb with beneficial healing effect on skin disorders such as psoriasis, eczema and acne, and especially wound (10-15). Traditionally, Chamomile is thought to have benefits as a sedative, spasmolytic, and anti-inflammatory agent (16). On the other hand, *Rosemarinus officinalis* (rosemary) is a plant with reported antioxidant activity. A number of components have been identified responsible for the antioxidant property of rosemary. The main antioxidant effect is attributed to three phenolic diterpenes including carnosic acid, carnosol and rosmarinic acid (17). Regarding antioxidant property of rosemary, it seems useful for burn wound healing.

In the present study, we examined the effect of ROE and MCE and combination of them on acute cutaneous heat-induced burn injury in rat.

Materials and methods

Extractions

The aerial parts of rosemary were collected from the Institute of Medicine of Plants-ACECR in NOV 2009 and were air-dried at room temperature. Extract was prepared using 100 g dried and powdered aerial parts of rosemary with 95% methanol solution and then the methanol extract was evaporated under reduced pressure (20 g dry weight corresponding to 9.4 %). The dry chomomile flowers were obtained from the Institute of Medicinal Plants (ACECR) in NOV 2009 and dried at room temperature. The chomomile dried powder was extracted by methanol 95% by percolation and then methanol was evaporated (15 g dry weight corresponding to 9.4%). The extracts were dissolved in the cream basis that is containing 15% net extracts. Cream was made by mixing of 15g dry weight of ROE or MCE in 85 g eucerin. In the combination form, 7.5 g of each extract was dissolved in 85 g eucerin.

Experimental model and method

Rats weighting 250-300 g from animal house of TUMS were accommodated in standards temperature (25 °C) and light (12 h light, 12 h dark). A total of 16 rats were used with equal numbers being assigned to each of four groups including control, ROE, MCE, and the combination (ROE-MCE) groups. On the first day, animals were anaesthetized by injection of pentobarbital (50 mg/kg, IP) and then a full-thickness circular 15-20 mm diameter burn wound was created using an electrical heater (200 °C for 15-20 sec) on dorsal part of the shaved rats. The underlying skin was cleaned with normal saline. Animals bearing third-degree burn wounds were distributed into four groups each containing 5 animals. Treatment groups were dressed three times daily with ROE, MCE, and ROE-MCE while controls received only eucerin[®] for 14 days. Before taking picture by a digital camera, the wounds were flushed by sterile saline to remove debris and to clean the wound area. The distance of camera to wound was fixed by a fixer set to standardize scoring according to wound area and appearance of new fresh epithelium. The captured images were examined by Image Mixle software to evaluate wound area (WA). Improvement symptoms of dermal burn injury was proved by degree of wound improvement, proliferated tissue, and formation of epithelium in disturbed dermis. The improvement percentage (IP) of wound healing was calculated according to the following formula:

Healing rate = $\frac{(1 \text{th day WA}) - (15 \text{th day WA})}{1 \text{th day WA}}$

Histochemical analysis

Granulated tissue was collected on the 15^{th} day and preserved in 10% buffered formalin. Series of 3-4 μ m thickness sections were prepared and stained with haematoxylin and eosin and photographed under 100 x magnifications (18, 19).

Statistical Analyses

Results were analyzed by SPSS, version 16. One-way ANOVA followed by Tukey's posthoc tests were used to evaluate changes between groups. A *P*-value of less than 0.05 was considered significant.

Results

Degree of wound improvement

Data are shown in Figures 1. The percentage of wound healing in the groups of controls, ROE, CME, and RME-CME were 9.8, 48.2, 58.5, and 88.5, respectively. The rate of healing by all treatment groups was significantly higher than that of controls. Meanwhile the combination of RME and MCE was significantly more effective than that of each alone.

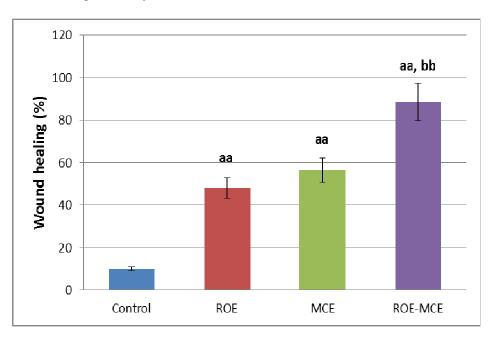

Figure 1. Rate of wound healing in various groups.

Groups included *Rosemarinus officinalis's* extract (ROE), *Matricaria chamomilla's* extract (MCE), and their combination (ROE-MCE). The captured images were examined by Image Mixle software to evaluate wound area (WA). The healing rate was calculated on 15th day of treatment according to the formula: (1th day WA)-(15th day WA))/(1th day WA)

^{aa}Significantly different from control at P<0.001; ^{bb}Significantly different from ROE and MCE at P<0.001.

Abdolghaffari et al.

1st day7th day15th dayROEImage: Second second

Macroscopic pictures of wound area on the days 1, 7, and 15 of treatment in various groups are shown in Figure 2.

Figure 2. Macroscopic pictures of wound area in various groups.

Groups included *Rosemarinus officinalis's* extract (ROE), *Matricaria chamomilla's* extract (MCE), and their combination (ROE-MCE). The images were captured by a digital camera on the days 1, 7, and 15 of treatment.

Histopathological study

Data are shown in Figure 3. Improvement in treatment groups in terms of tissue proliferation and formation of epithelium was evident in comparison to treatment groups. The rate of epithelium formation in RME-CME group was significantly higher than that of each alone.

Discussion

Wound healing is quite a complicated process involving epidermal regeneration, fibroblast proliferation, neovascularization and synthesis. Although there have been some treatments, the best treatment still remains complicated. Many investigations have considered acceleration and whether the duration of wound healing could be shortened. In many previous studies, natural products for the treatment of burn wounds have been used, but these were mainly aimed at controlling infectious (20,21). Anti-inflammatory activity of certain natural products play a main role in the healing of burn wound (22). Constituents of MCE include terpenoids, flavonoids, coumarins, and mainly chamazulene, apigenin, and bisabolol (23). Drugs with anti-inflammatory, antibacterial or antioxidant properties may be good candidate for burn wound healing like MCE that has all of these properties (13, 14, 15). On the other hand, RME is found to have anti microbial, anti bacterial, anti fungal (24) and anti cancer effects (25). α -Pinene, bornyl acetate, camphor, and 1,8-cineole are anti microbial compounds in the RME (26).

Abdolghaffari et al.

Many compounds have been separated from RME containing diterpenes, steroids, and triterpenes. Two phenolic diterpenes that have shown antioxidant effects are carnosic acid and carnosol (15, 28-30). One of the factor that impair the healing process is free radicals that are generated at the site of injury causing damage to cellular membranes, nucleotides, proteins and lipids (31). Therefore it would not be surprising if it would be concluded that wound healing effects of RME comes mainly from its antioxidant potential (32-33). The present study showed a marked synergistic effect of RME and MCE in the wound healing, thus this mixture can be a good candidate for achieving faster healing of wounds, without complications.

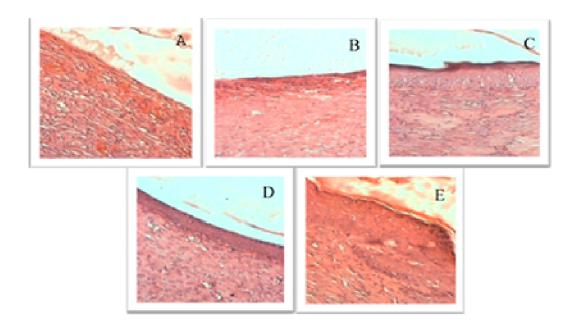

Figure 3. Histopathology of derm in various groups.

A: Histogram from derms of animals treated by only eucerin as the cream base. Epithelium and tissue proliferation are not seen (H&E ×100). B: Histogram from derms of animals treated by MCE. Comparing with figure A, in the disturbed derm, formation of epithelium and tissue proliferation under the epithelium are seen (H&E ×100). C: Histogram from derms of animals treated by ROE. Comparing with A, in the disturbed derm, formation of epithelium and tissue proliferation under the epithelium are seen (H&E ×100). D: Histogram from derms of animals treated by Combination of MCE-ROE. Comparing with A, in the disturbed derm, formation of epithelium and tissue proliferation under the epithelium are seen (H&E ×100). D: Histogram from derms of animals treated by Combination of MCE-ROE. Comparing with A, in the disturbed derm, epithelium is completely formed and tissue proliferation under the epithelium are seen (H&E ×100). E. Histogram from not burned derms. Comparing with A, the epithelium and stratum corneum are clear (H&E ×100)

Acknowledgement

This study was partly supported by a grant from TUMS.

References

1. Allgöwer M, Schoenenberger GA, Sparkes BG. Burning the largest immune organ. Burns. 1995; 21;S7-47.

2. Endo S, Inada K, Yamada Y, Kasai T, Takakuwa T, Nakae H, Kikuchi M, Hoshi S, Suzuki M, Yamashita H, et al. Plasma tumour necrosis factor-alpha (TNF-alpha) levels in patients with burns. Burns. 1993; 19:124-7.

3. Nakae H, Endo S, Inada K, Yamashita H, Yamada Y, Takakuwa T, et al. Plasma concentrations of type II phospholipase A2, cytokines and eicosanoids in patients with burns. Burns. 1995;21:422-6.

4. Yamada Y, Endo S, Inada K. Plasma cytokine levels in patients with severe burn injury: with reference to the relationship between infection and prognosis. Burns. 1996; 22:587–593.

5. Nakae H, Endo S, Inada K, Yamada Y, Takakuwa T, Yoshida M. Plasma levels of endothelin-1 and thrombomodulin in burn patients. Burns. 1996; 22:594–597.

6. Nakae H, Endo S, Inada K, Takakuwa T, Kasai T. Changes in adhesion molecule levels in sepsis. Res Commun Mol Pathol Pharmacol. 1996;91:329–38.

7. Nakae H, Endo S, Inada K, Takakuwa T, Kasai T, Yoshida M. Chronological changes in the complement system in patients with sepsis. Surg Today. 1996; 26:225–29.

8. Yamada Y, Endo S, Shibata M, et al. Interleukin 1 receptor antagonist and interleukin 10 levels clearly reflect hemodynamic during septic shock. Crit Care Shock. 1999; 1:27–31.

9. Nwomeh BC, Yager DR & Cohen IK. Physiology of the chronic wound. Clin Plast Surg. 1998; 25: 341-56.

10. Carl W, Emrich LS. Management of oral mucositis during local radiation and systemic chemotherapy: a study of 98 patients. J Prosthet Dent. 1991; 66: 361-9.

11. Fidler P, Loprinzi CL, O'Fallon JR, Leitch JM, Lee JK, Hayes DL, Novotny P, Clemens-Schutjer D, Bartel J, Michalak JC. Prospective evaluation of a chamomile mouthwash for prevention of 5-FU-induced oral mucositis. Cancer. 1996; 77: 522-5.

12. Aertgeerts P, Albring M, Klaschka F, Nasemann T, Patzelt-Wenczler R, Rauhut K, Weigl B. Comparative testing of Kamillosan cream and steroidal (0.25% hydrocortisone, 0.75% fluocortin butyl ester) and non-steroidal (5% bufexamac) dermatologic agents in maintenance therapy of eczematous diseases. Z Hautkr. 1985; 60: 270-7.

13. Tubaro A, Zilli C, Redaelli C, Loggia RD. Evaluation of antiinflammatory activity of a chamomile extract after topical application. Planta Med. 1984; 50:359.

14. Aggag ME, Yousef RT. Study of antimicrobial activity of chamomile oil. Planta Med. 1972; 22:140-4.

15. Mann C, Staba EJ. The chemistry, pharmacology, and commercial formulations of chamomile. In: Herbs, spices, and medicinal plants: Recent advances in botany, horticulture and pharmacology. Edits,. L.E. Craker and J.E. Simon, vol. 1. pp 235-280 Oryx Press, Phoenix, AZ. 1986.

16. O'Hara M, Kiefer D, Farrell K, Kemper K. A review of 12 commonly used medicinal herbs. Arch Fam Med. 1998; 7:523-36.

17. Frankel EN, Huang SW, Aeschbach R, Prior E. Antioxidant activity of a rosemary extract and its constituents, carnosic acid, carnosol, and rosmarinic acid, in bulk oil and oil-in-water emulsion. J Agric Food Chem. 1996; 44: 131–35.

18. Bairy KL, Somyaji SN, Rao CM. An experimental model to produce partial thickness burn wound. Ind J Exp Biol. 1997;37:70–2.

19. Srikanth D, Shenoy RR. The effects of topical (gel) astemizole and terfenadine on wound healing. Ind J Pharmacol. 2008;40:170–4.

20. Muhammad HS, Muhammad S. The use of Lawsoniainermis Linn. (Henna) in the management of burn wound infections. Afr J Biotechnol 2005; 4:934-7.

21. Gregory SR, Piccolo MT, Piccolo MS, Heggers JP. Comparison of propolis skin cream to silver sulfadiazine: A naturopathic alternative to antibiotics in treatment of minor burns. J Altern Complement Med 2002; 8:77-83.

22. Rodriguez-Bigas M, Cruz NI, Suarez A. Comparative evaluation of aloe vera in the management of burn wounds in guinea pigs. Plast Reconstr Surg 1988; 81:386-9.

23. Jarrahi M. An experimental study of the effects of Matricariachamomilla extract on cutaneous burn wound healing in albino rats. Nat Prod Res. 2008; 22:422-7.

24. Oluwatuyi M, Kaatz GW, Gibbons S. Antibacterial and resistance modifying activity of Rosmarinus officinalis. Phytochemistry. 2004; 65:3249-54.

25. Leal PF, Braga ME, Sato DN, Carvalho JE, Marques MO, Meireles MA. Functional

properties of spice extracts obtained via supercritical fluid extraction. J Agric Food Chem. 2003; 51:2520-5.

26. Daferera DJ, Ziogas BN, Polissiou MG. GC-MS analysis of essential oils from some Greek aromatic plants and their fungitoxicity on Penicillium digitatum. J Agric Food Chem. 2000; 48:2576-81.

27. Cuvelier M, Berset C, Richard H (1994) Antioxidant constituentsin sage (Salvia officinalis). J Agric Food Chem. 42:665–669

28. Haraguchi H, Saito T, Okamura N, Yagi A. Inhibition of lipid peroxidation and superoxide generation by diterpenoids from Rosmarinus officinalis. Planta Med. 1995; 61(4):333-6.

29. Wenkert E, Fuchs A, McChesney JD. Chemical artifacts from the family Labiatae. J Org Chem; 1965; 30: 2931–34.

30. Aruoma OI, Halliwell B, Aeschbach R, Löligers J. Antioxidant and pro-oxidant properties of active rosemary constituents: carnosol and carnosic acid. Xenobiotica. 1992;22:257-68.

31. de Groot H, Rauen U. Tissue injury by reactive oxygen species and the protective effects of flavonoids. Fundam Clin Pharmacol. 1998; 12:249-55.

32. Hasani-Ranjbar S, Larijani B, Abdollahi M. A systematic review of the potential herbal sources of future drugs effective in oxidant-related diseases. Inflamm Allergy Drug Targets 2009; 8(1): 2-10.

33. Hasani-Ranjbar S, Larijani B, Abdollahi M. A systematic review of Iranian medicinal plants useful in diabetes mellitus. Arch Med Sci 2008; 4(3): 285–292.